

UNITRE (sede di Velletri)

Dottor Tarcisio NIGLIO
medico chirurgo

A dottò, che vor dì ?!?
dal “medichese” all’italiano

Il Cervello
ed il Sistema Nervoso
(prima parte)

Velletri, 01 febbraio 2024

Skull Anterior View

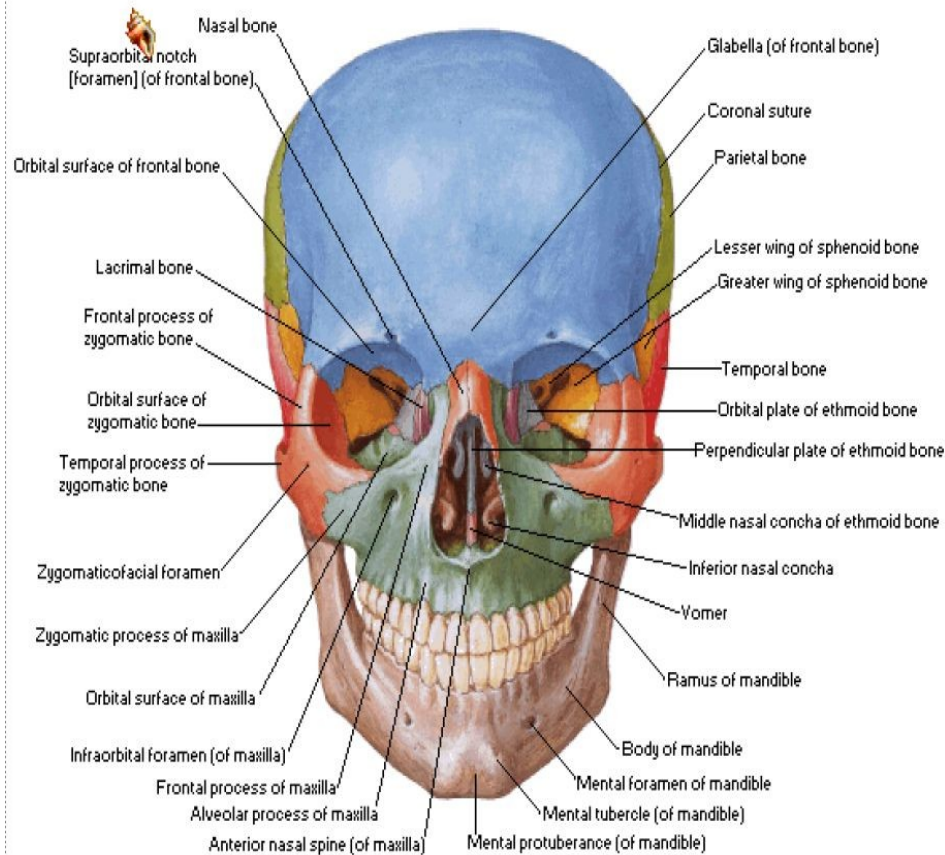

Skull Lateral View



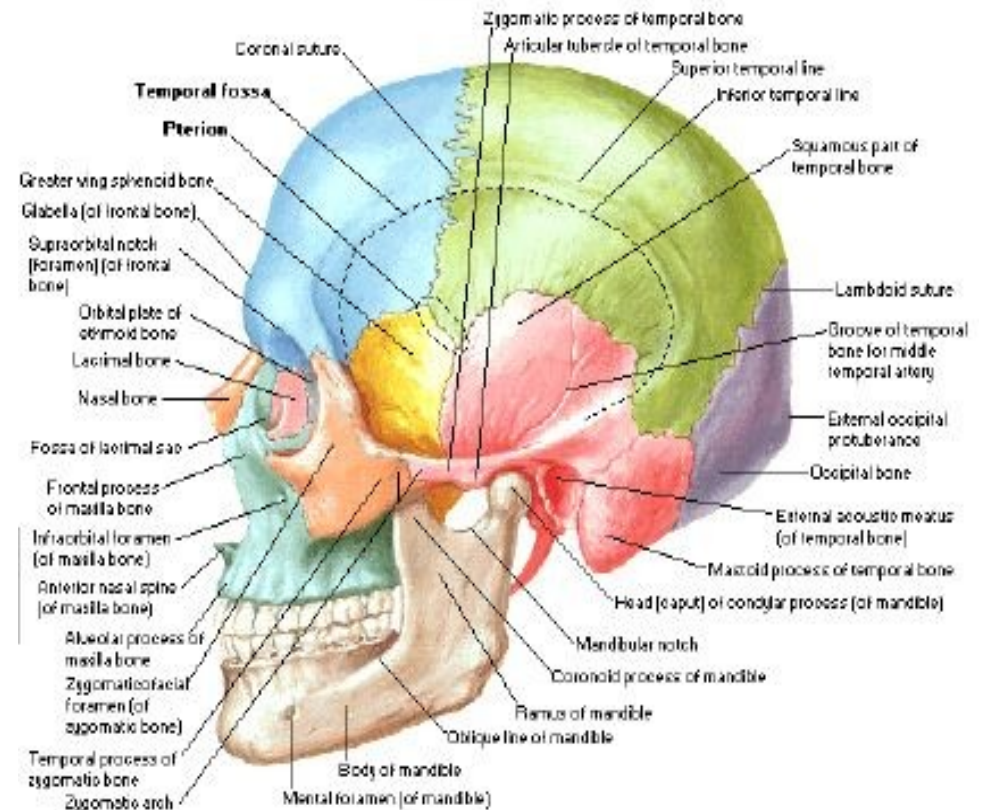

Bony Framework of Head and Neck

Lateral View



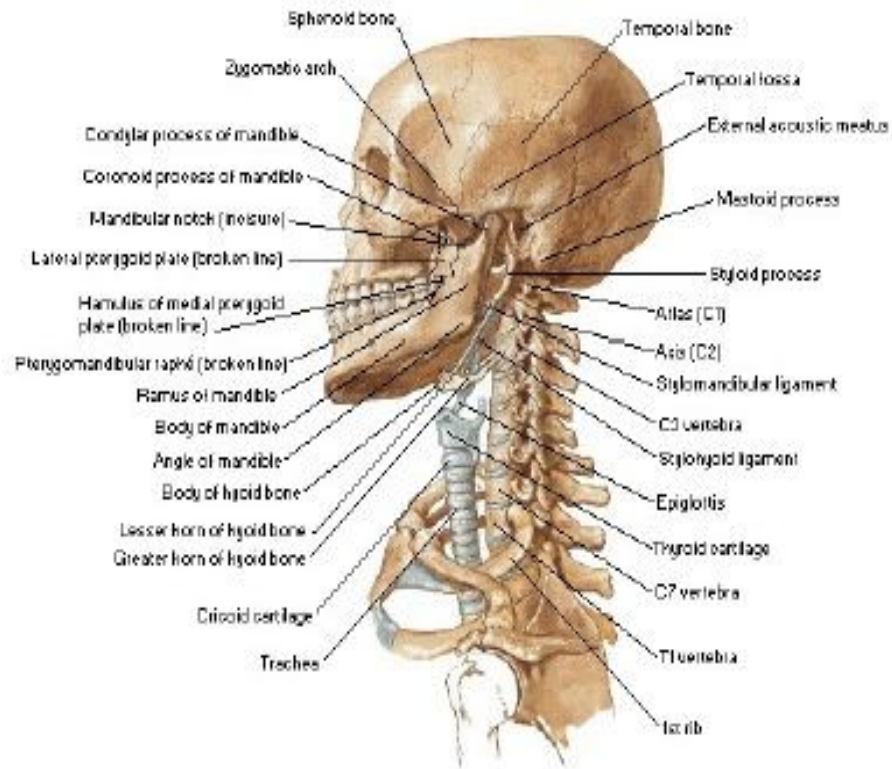

Cervical Vertebrae

Atlas and Axis

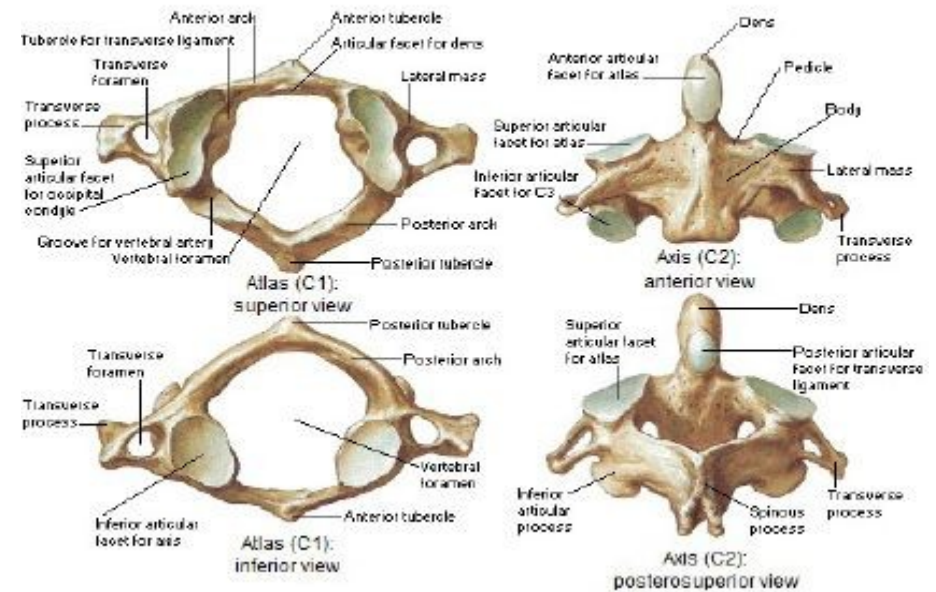

Cervical Vertebrae [C4 and C7]

Superior Views



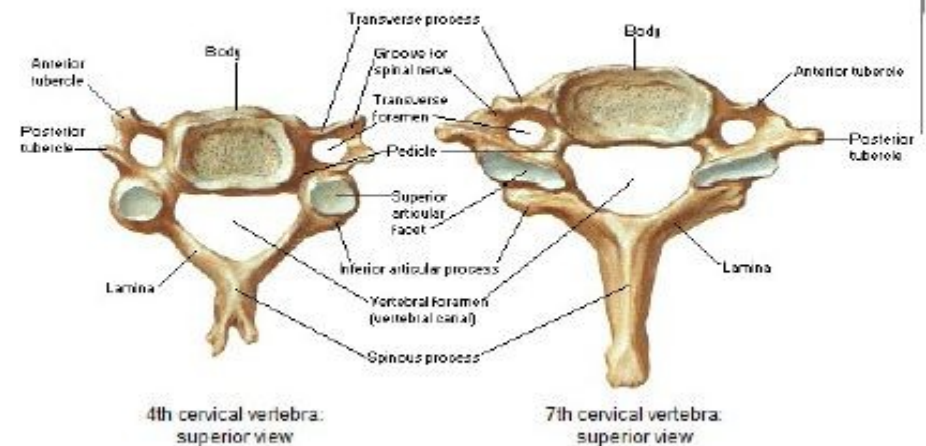

Cervical Vertebrae [C3-C5], Assembled Anterior View

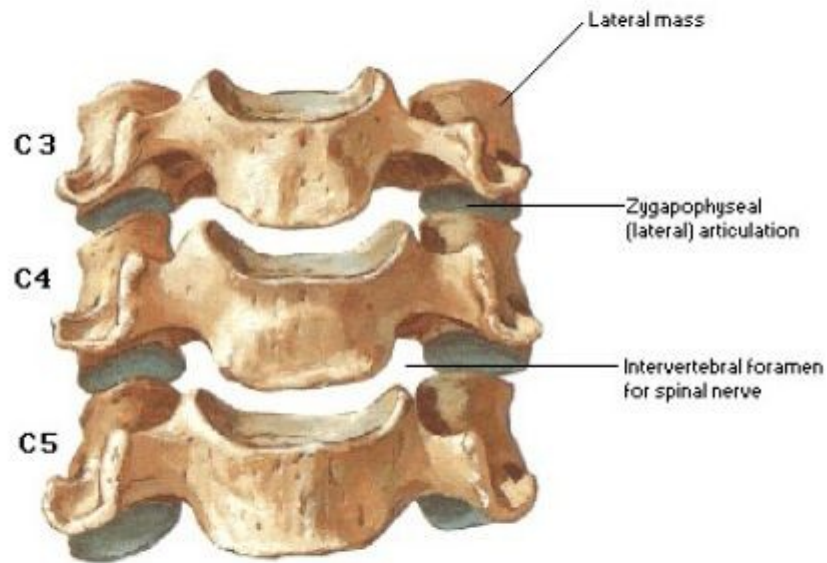

Sagittal Section - Medial View

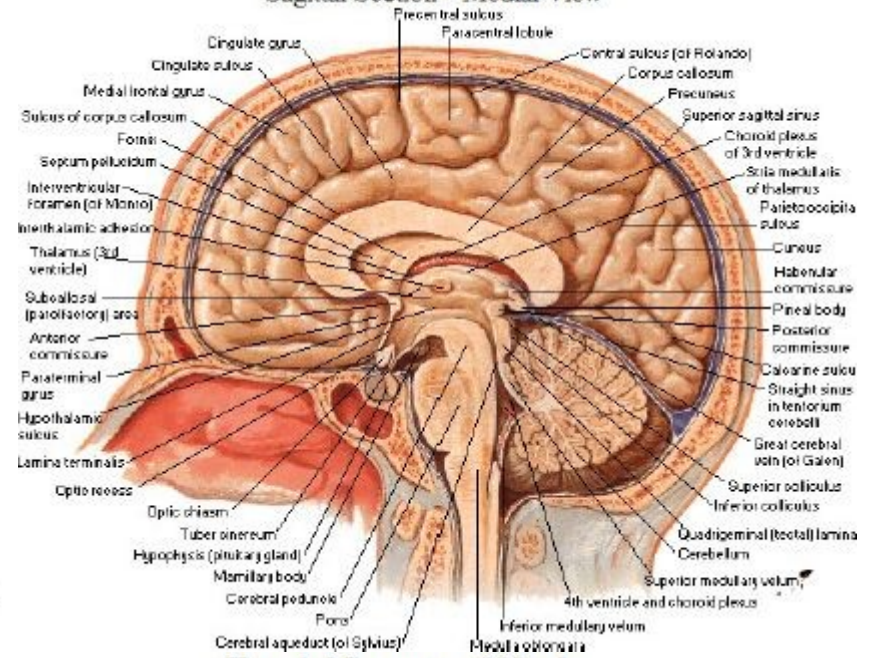

Fascial Layers of Neck Sagittal Section

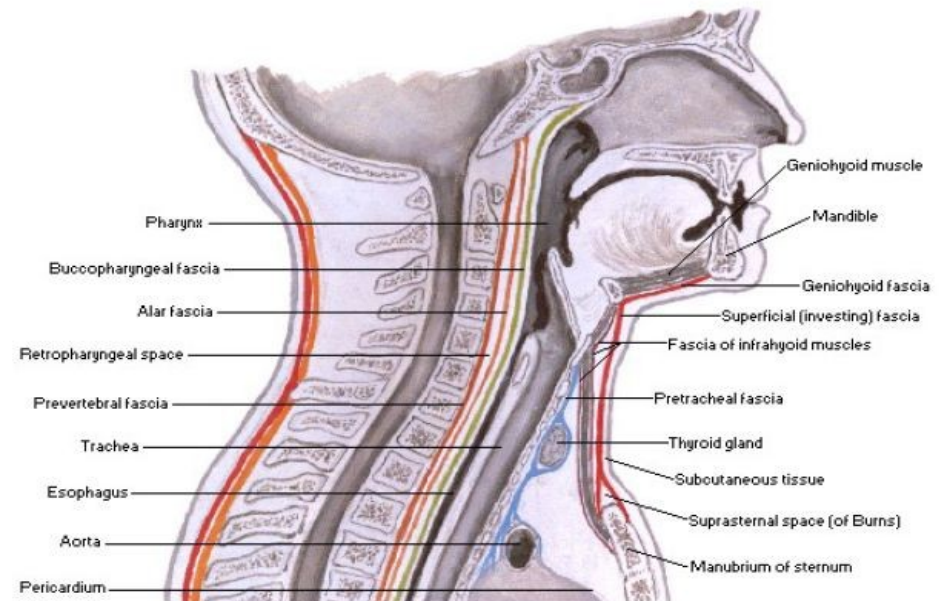

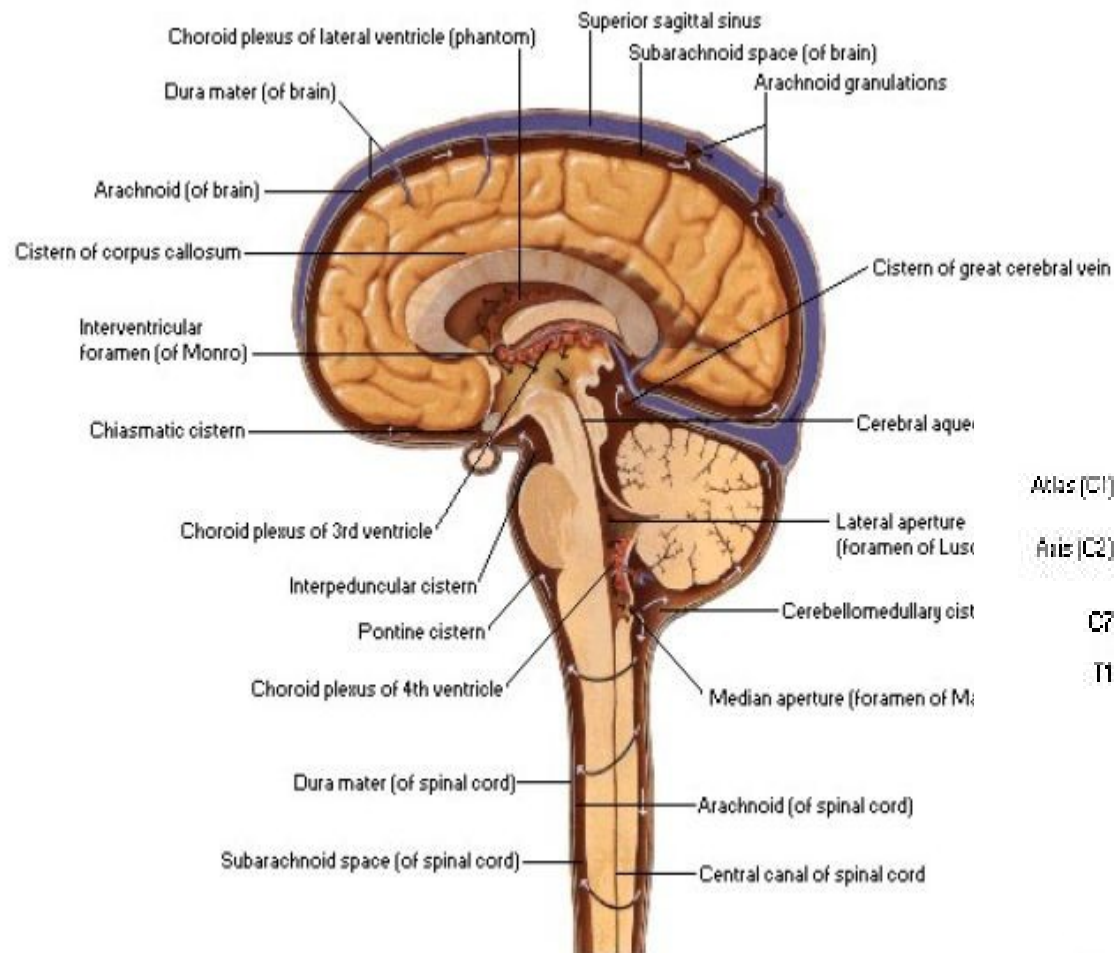

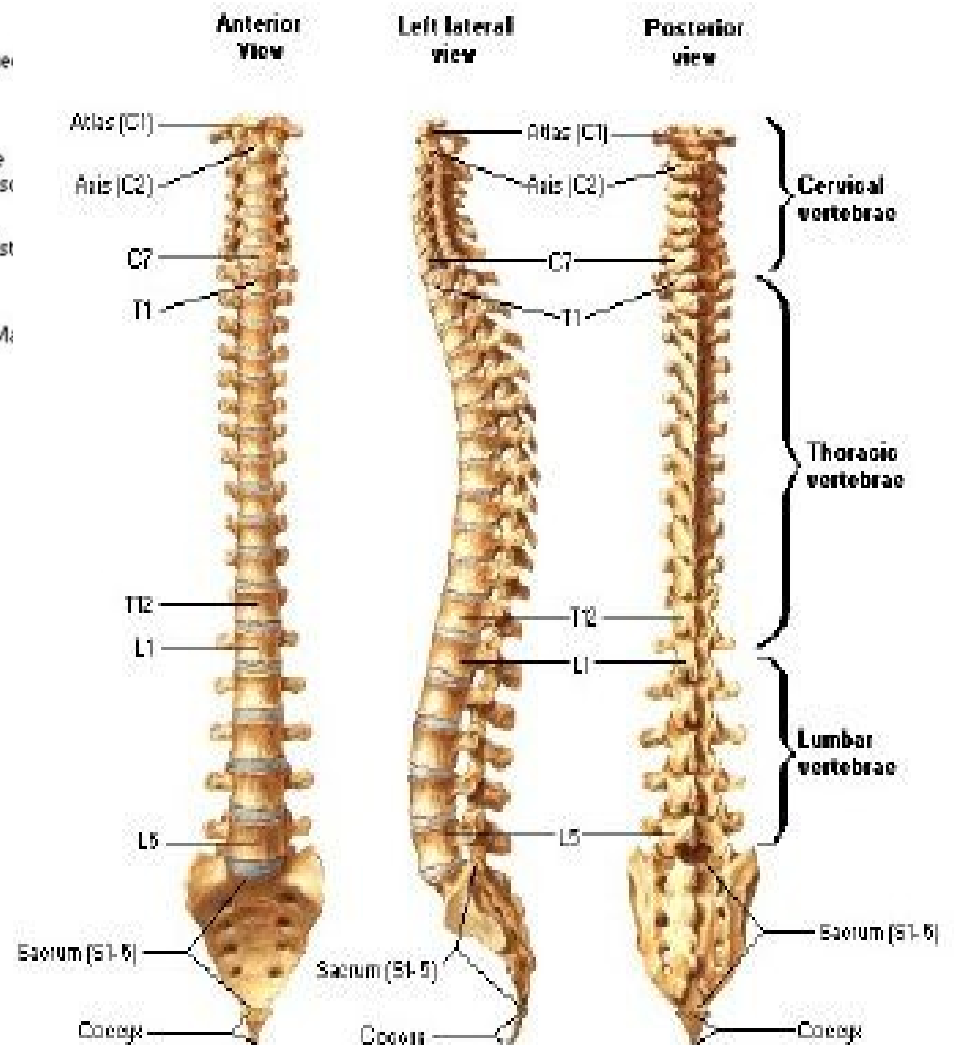

Superior View



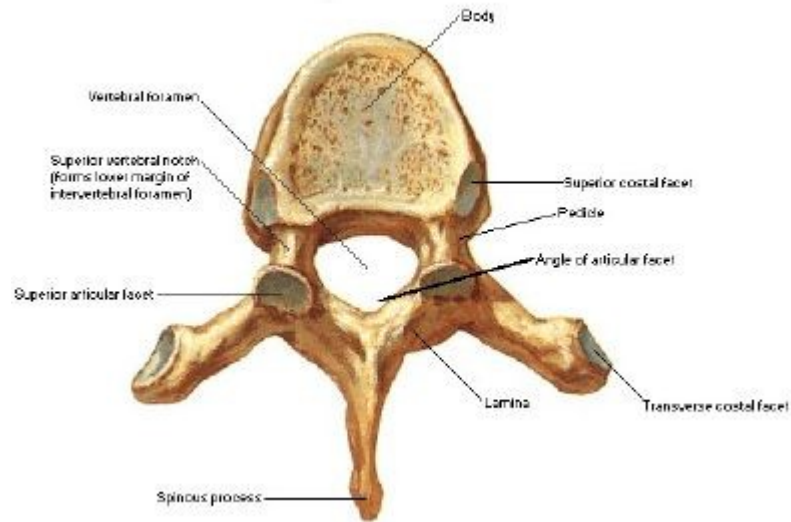

Section through Thoracic Vertebra



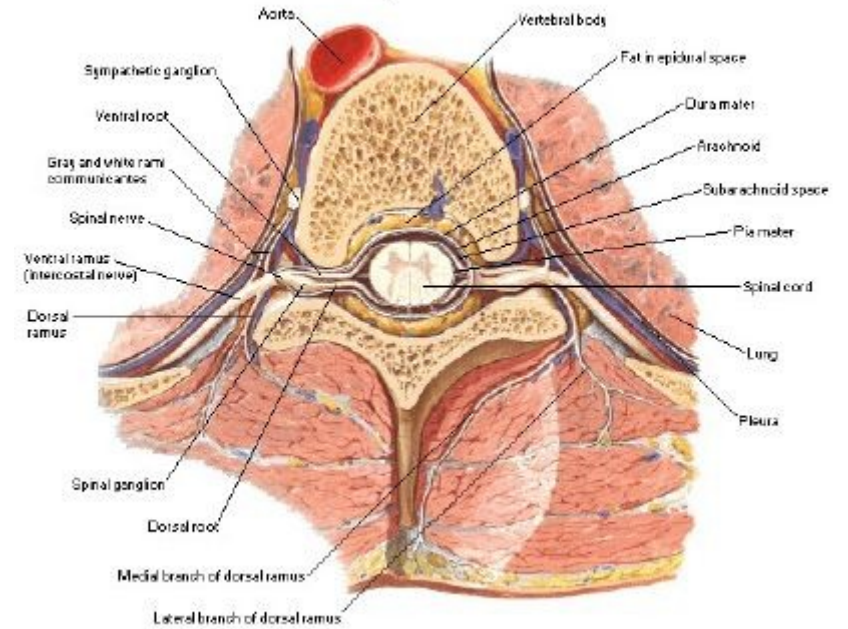

Left Lateral View



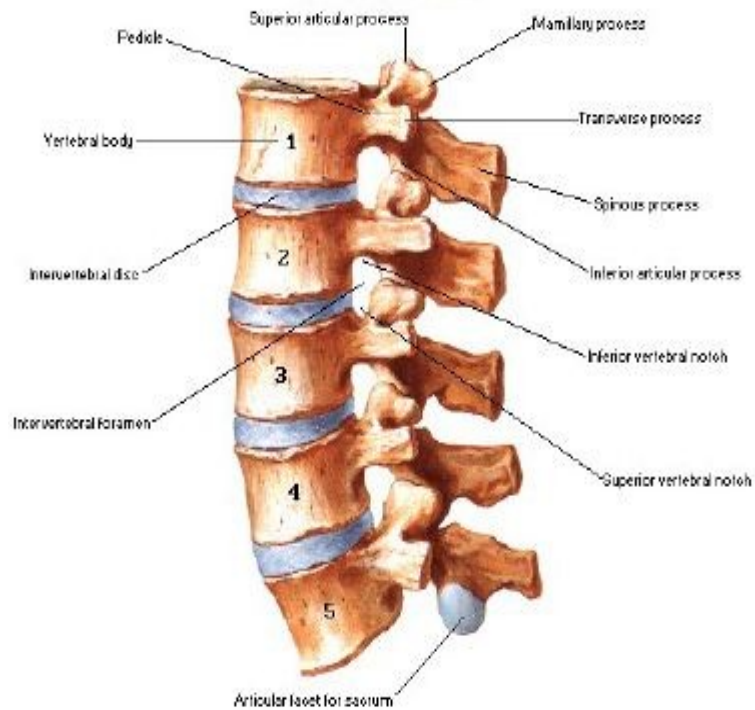

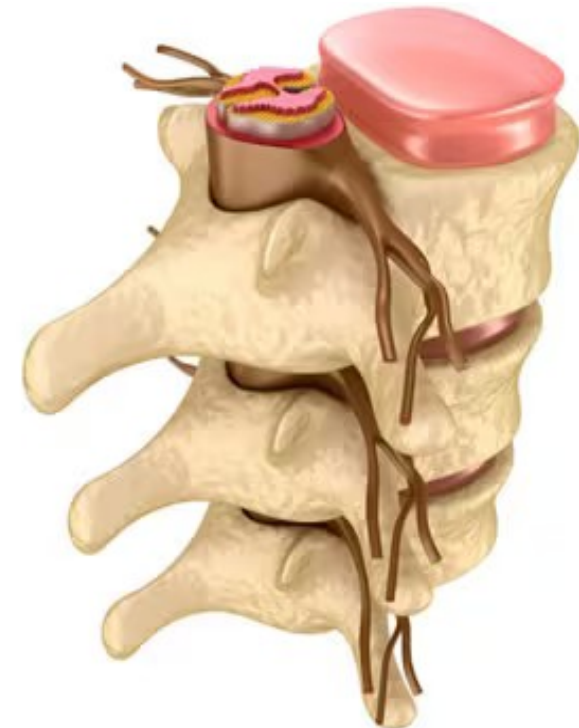

Levels of principal dermatomes

C5	Cleaves
C5,6,7	Lateral parts of upper limbs
C8,T1	Medial sides of upper limbs
C8	Thumb
C6,7,8	Hand
C8	Ring and little fingers
T4	Level of nipples
T10	Level of umbilicus
T12	Inguinal or groin regions

Level:
L1,2,3,
L4,5,6
L4
S1,2,3,
S1
S2,3,4

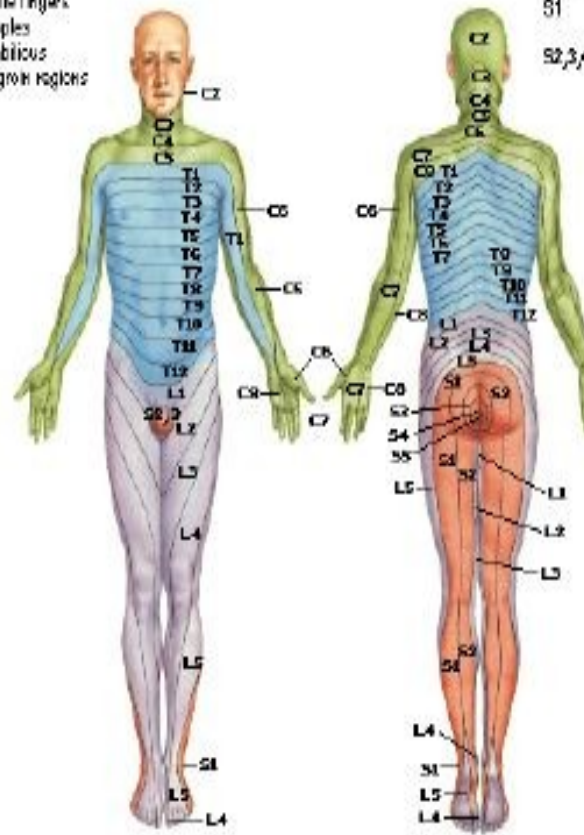

Schematic demarcation of dermatomes shown as distinct segments is actually considerable overlap between any two adjacent derms

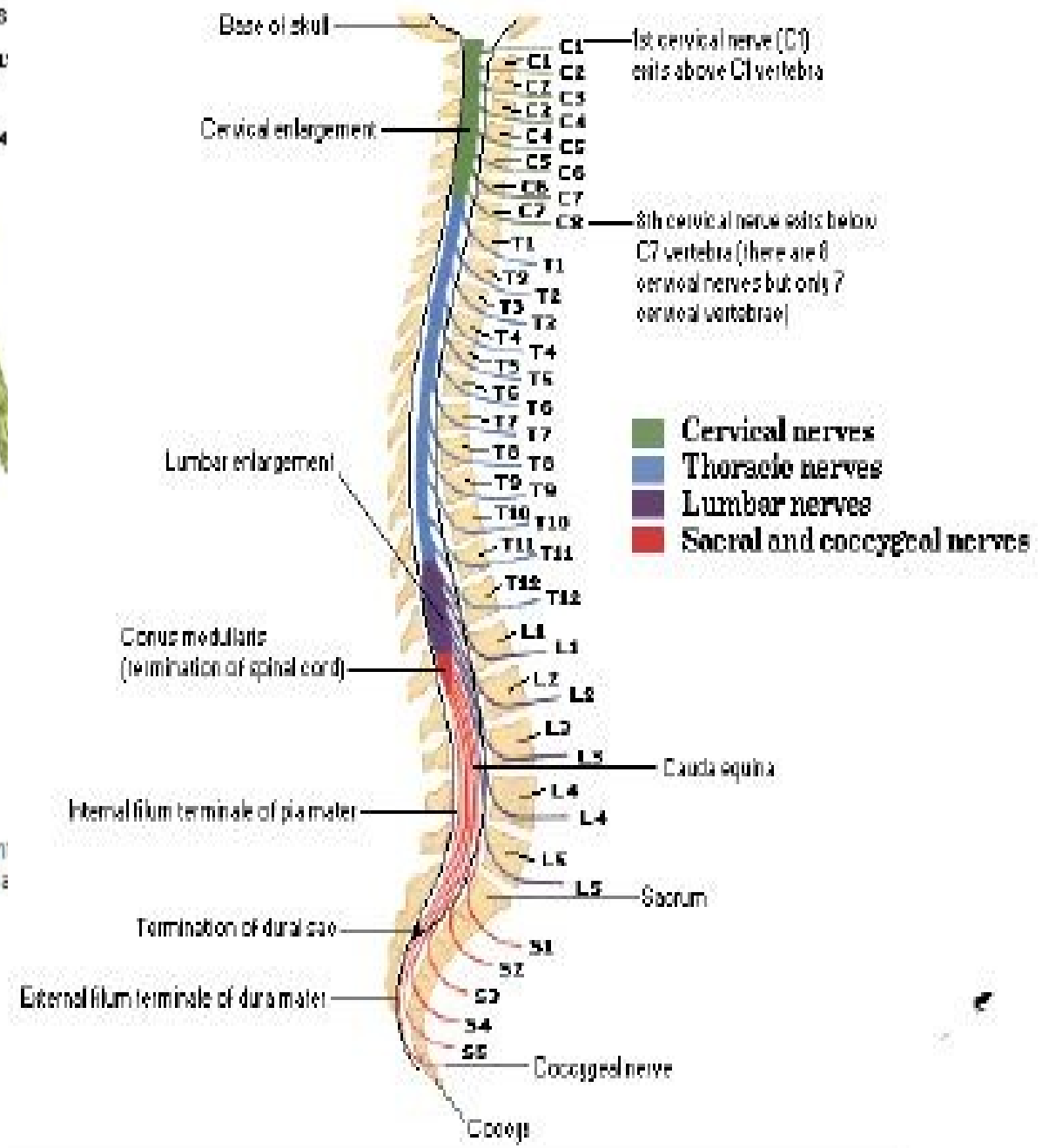

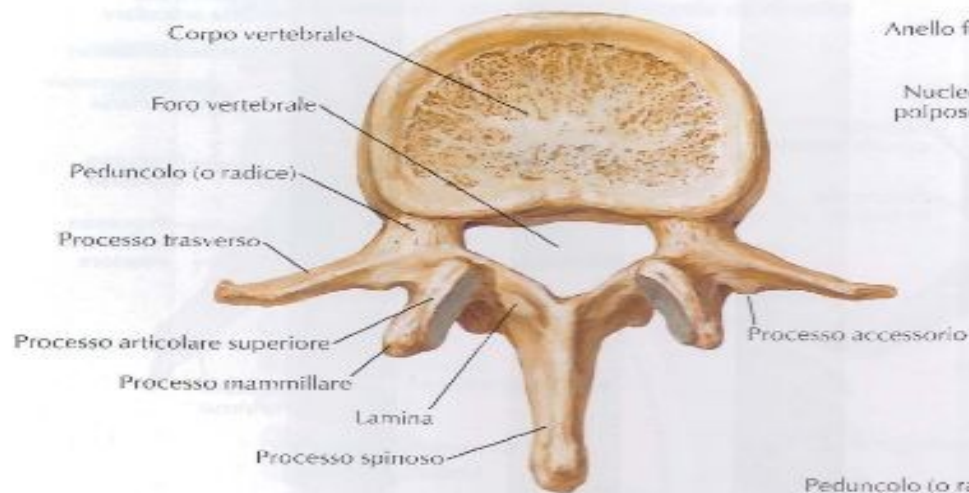

2^a vertebra lombare, veduta superiore



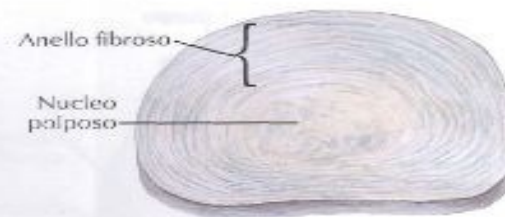

Disco intervertebrale

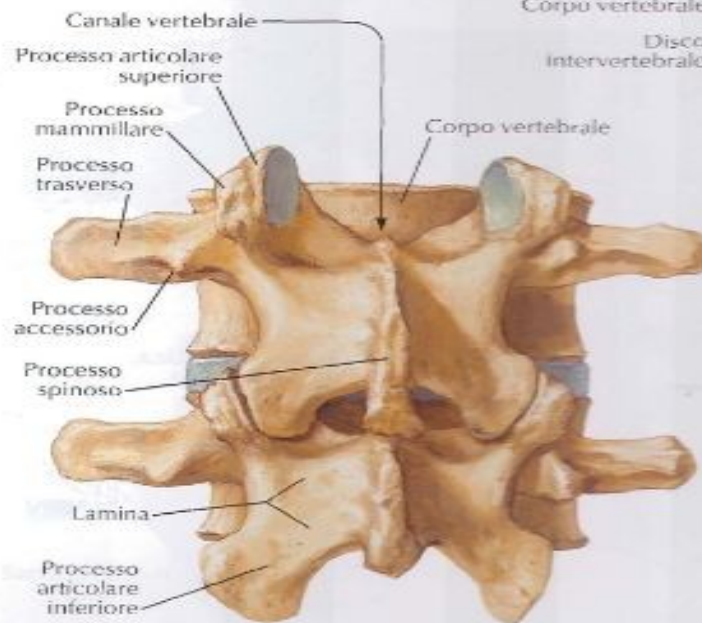

3^a e 4^a vertebre lombari, veduta posteriore



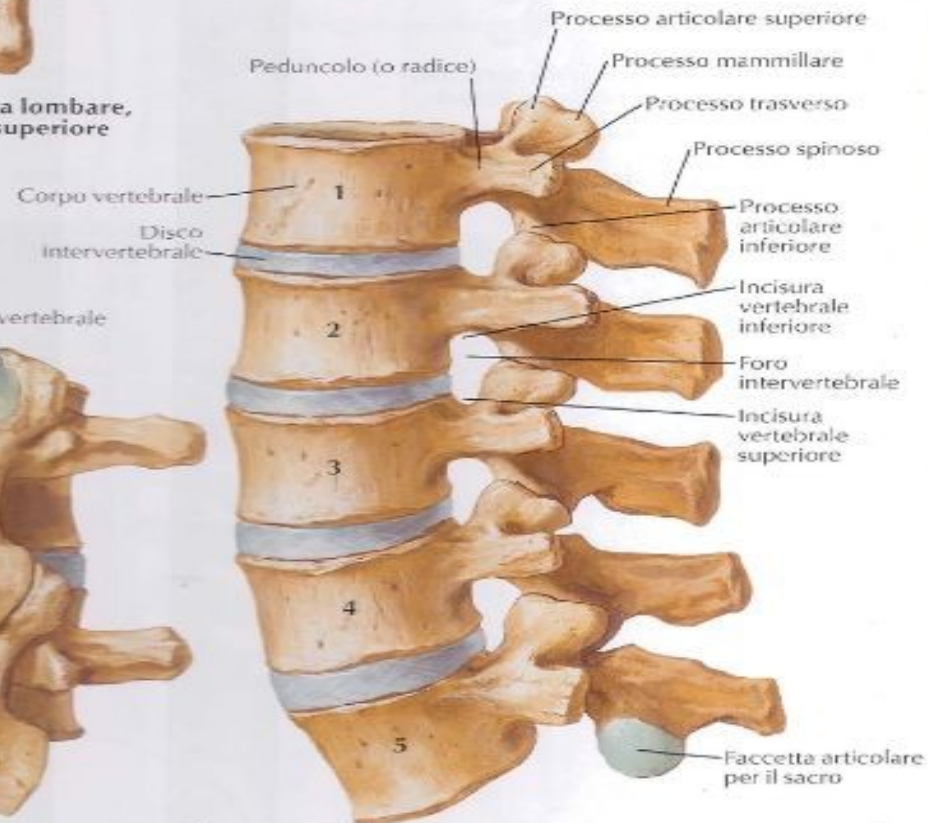

Vertebre lombari articolate, veduta laterale

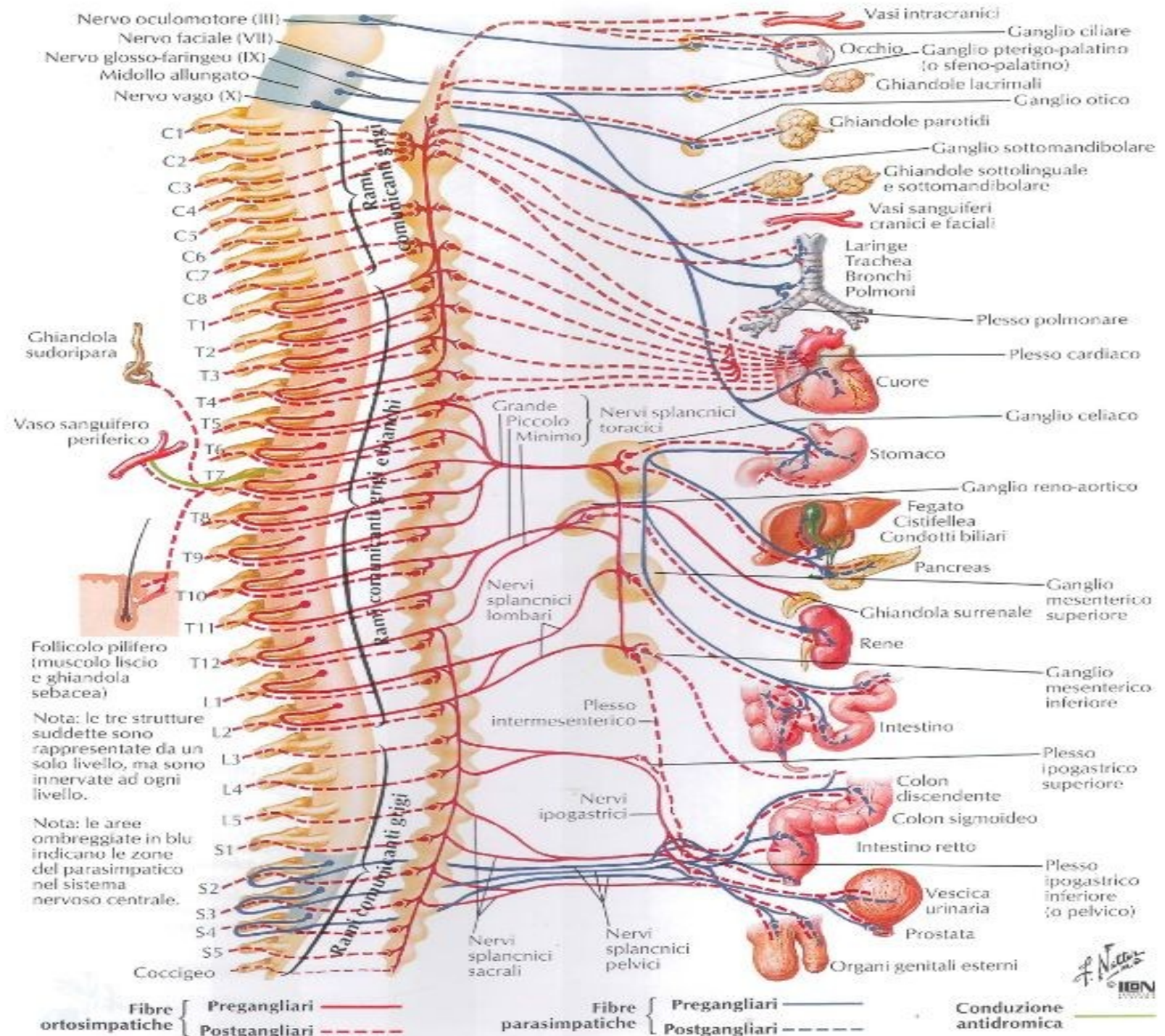

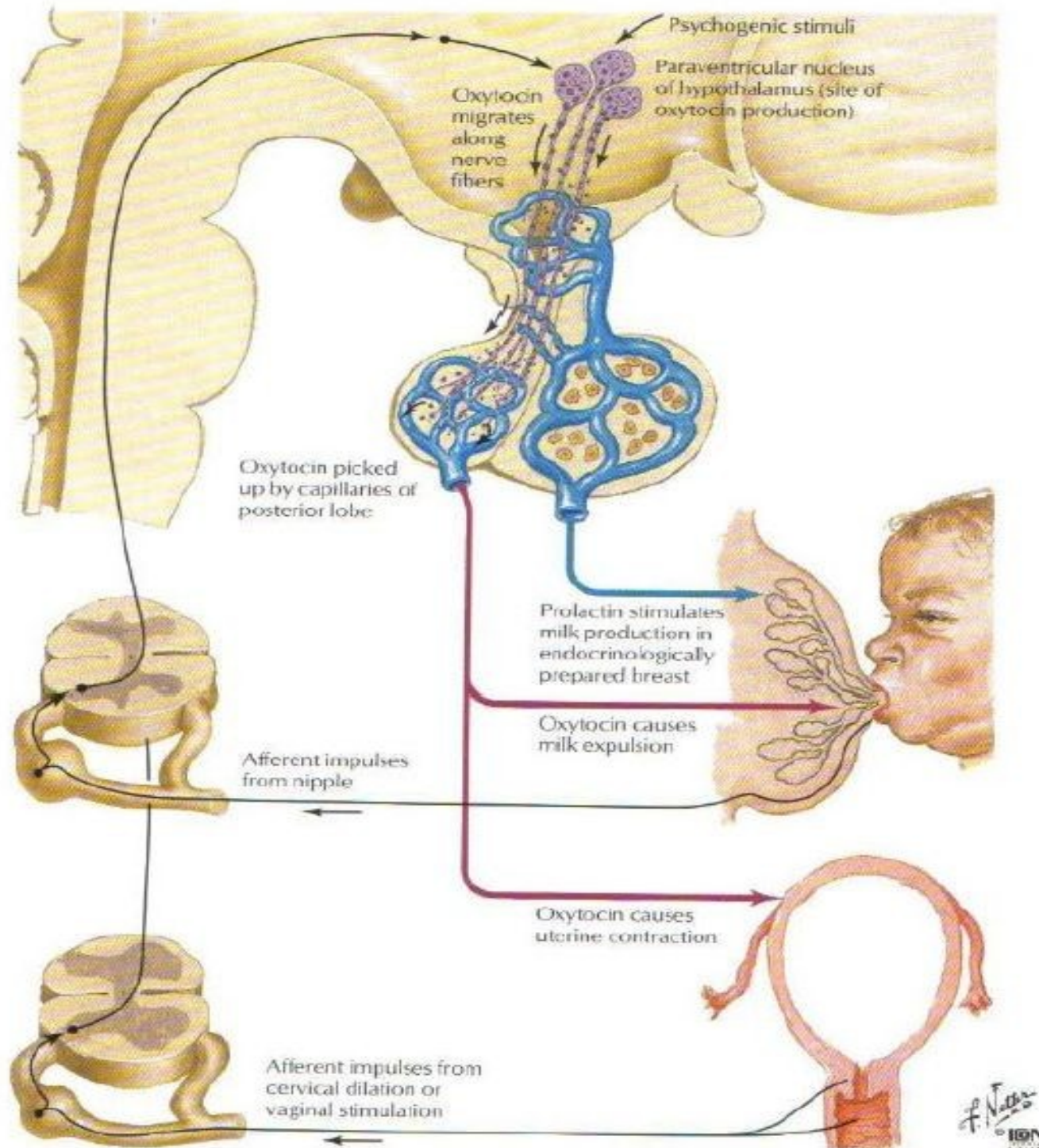

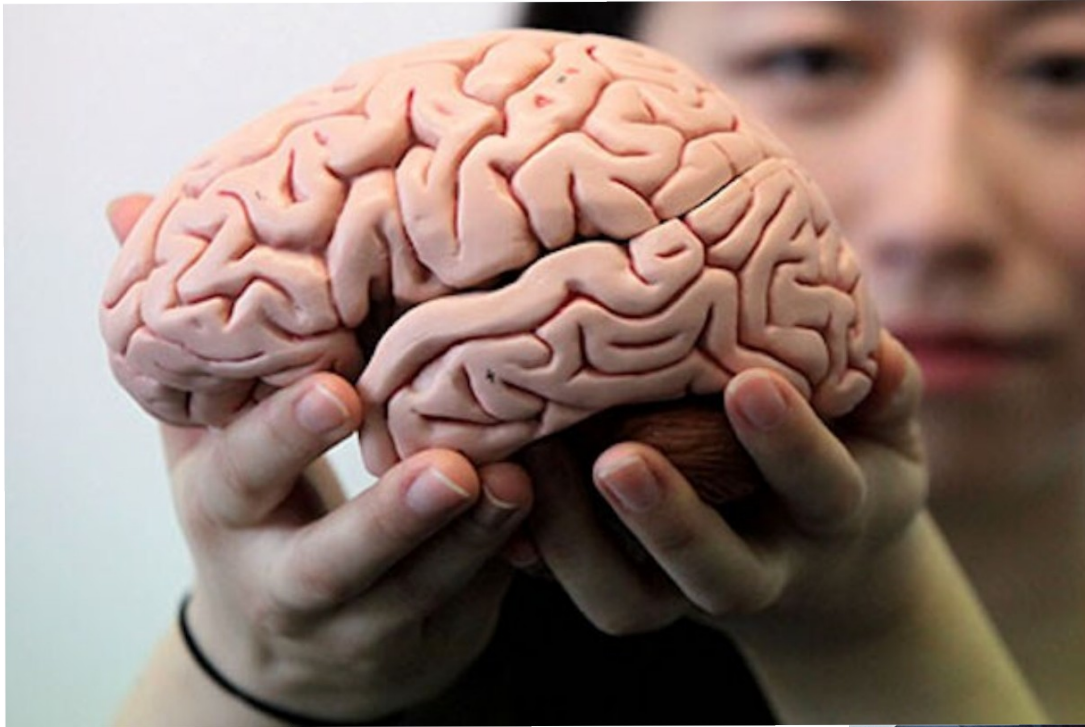

**1200-1350
grammi**







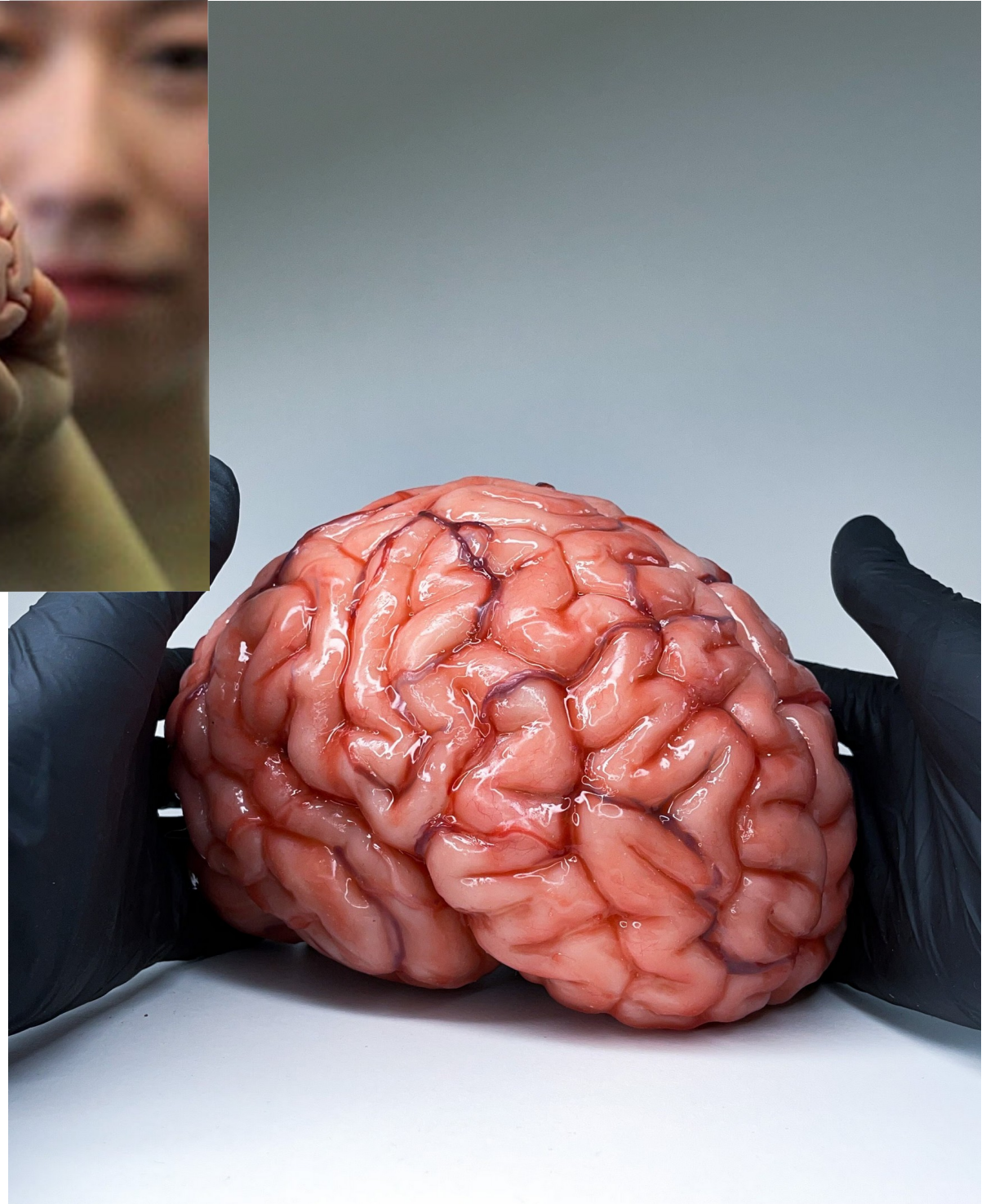

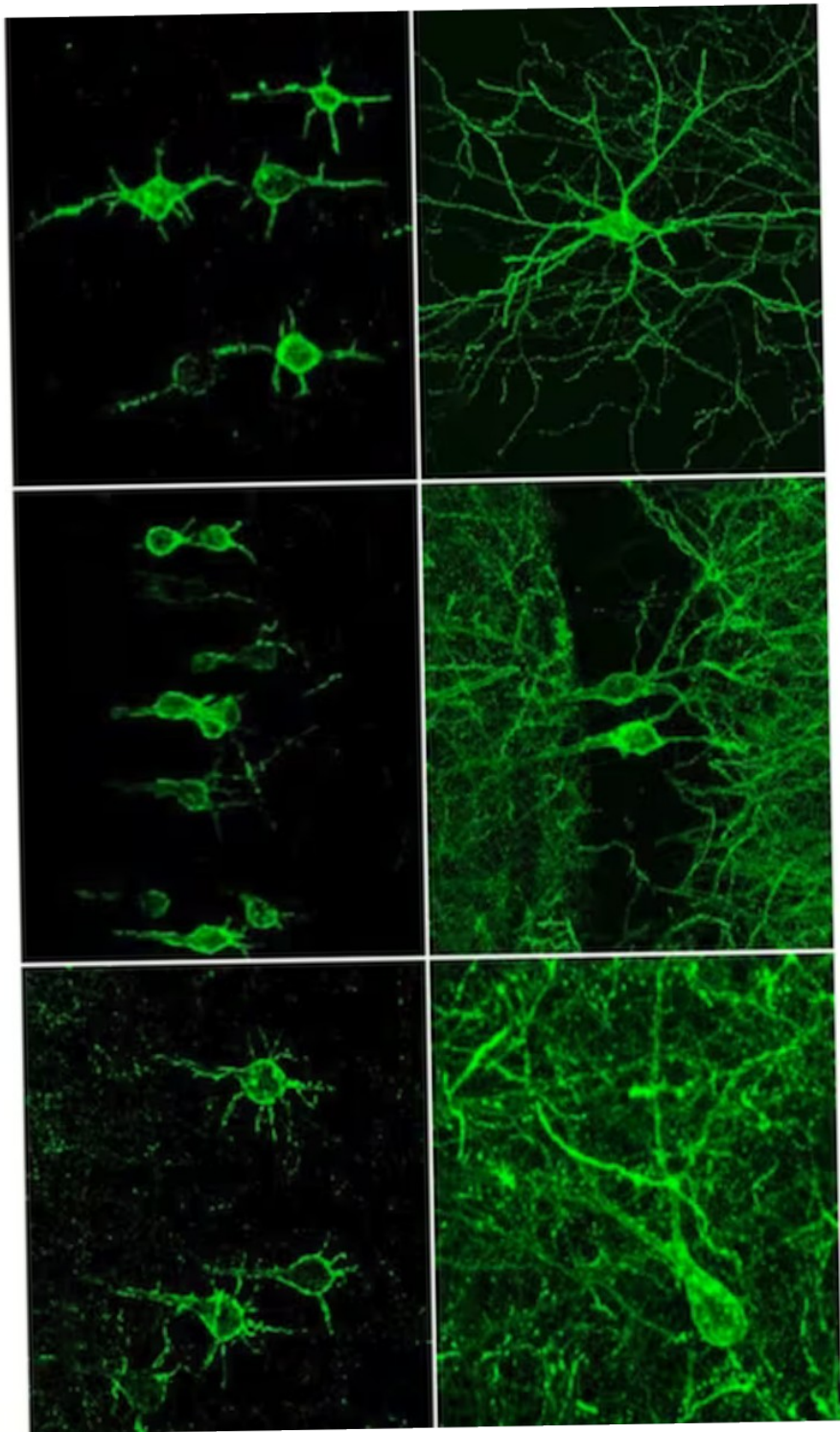

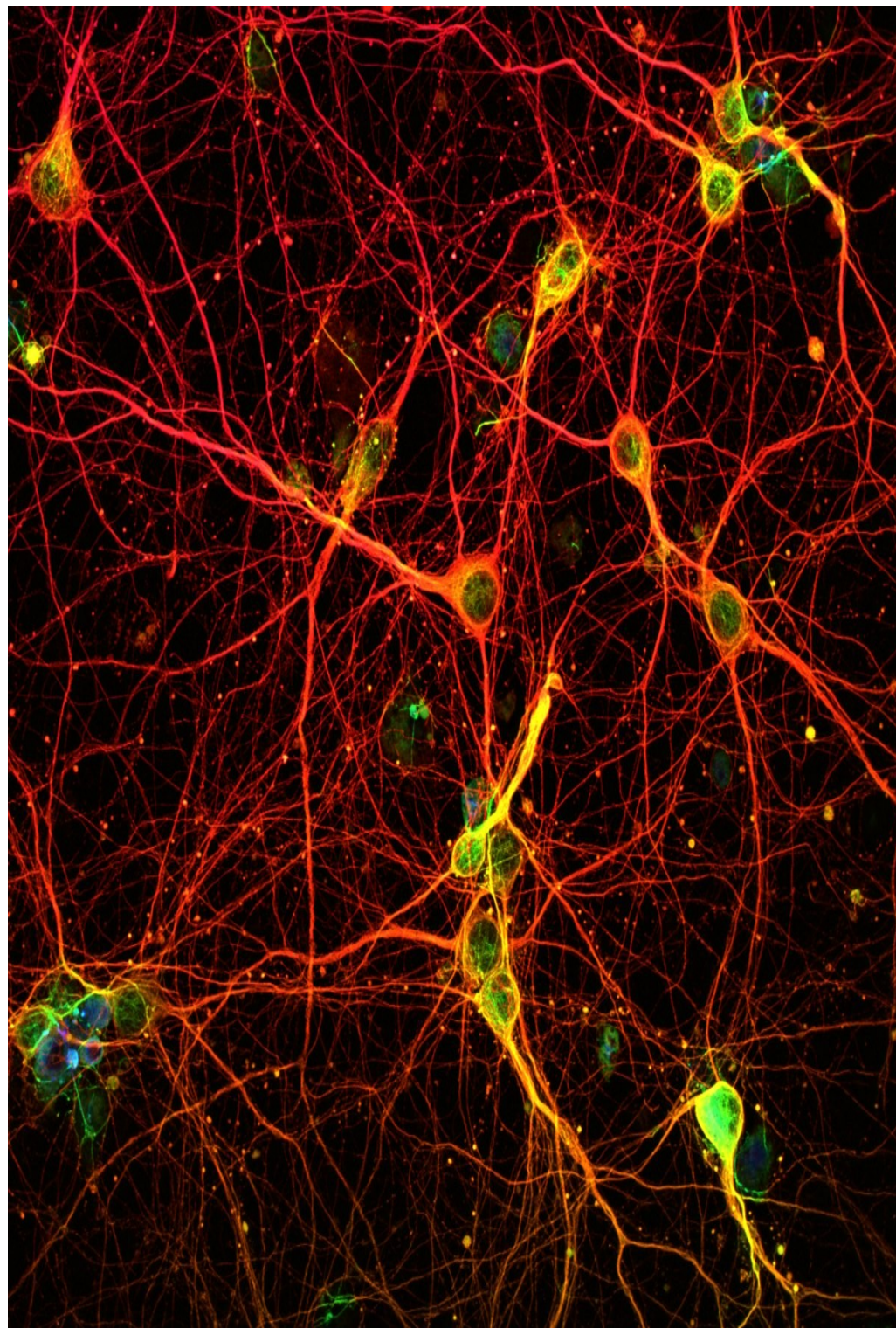

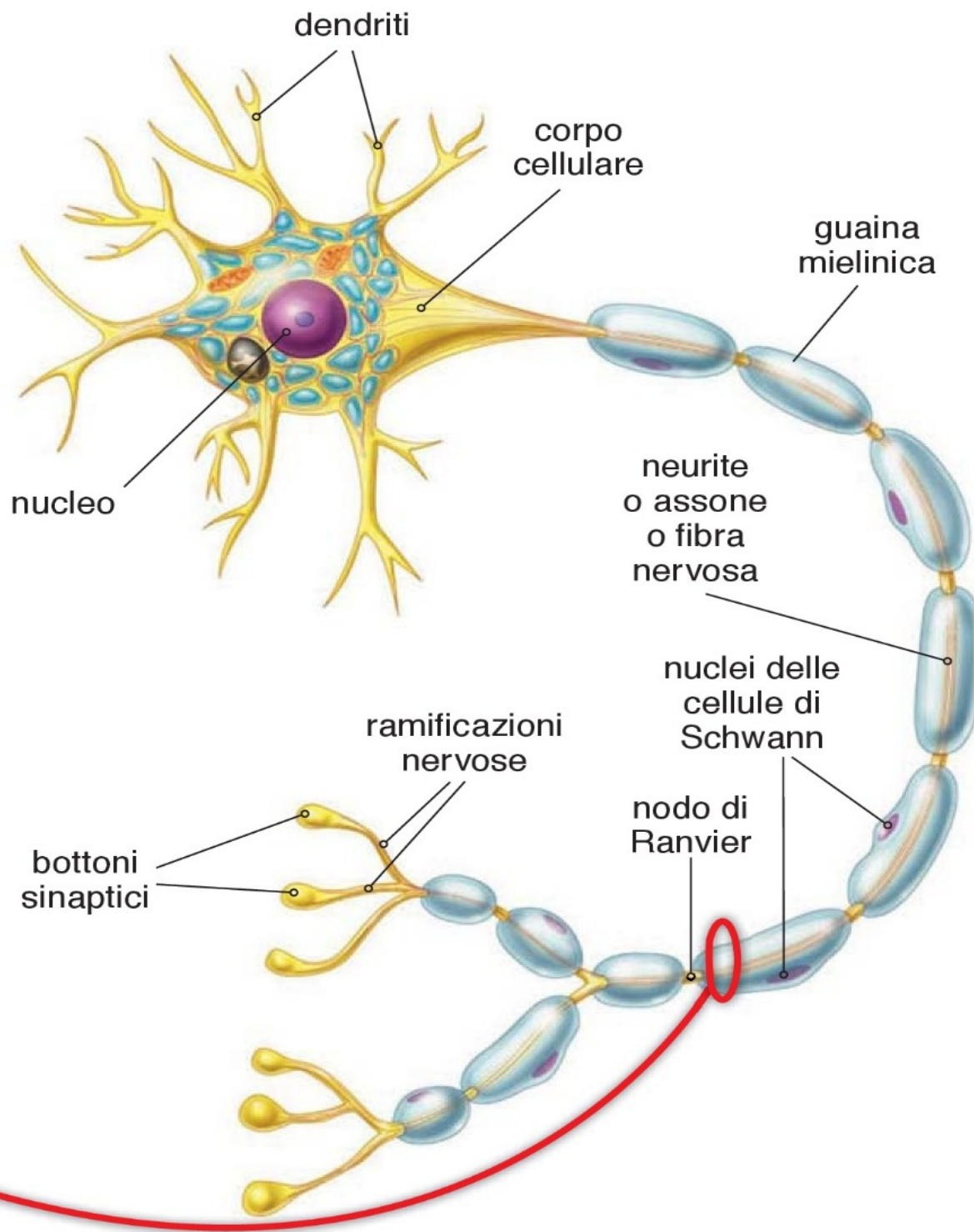

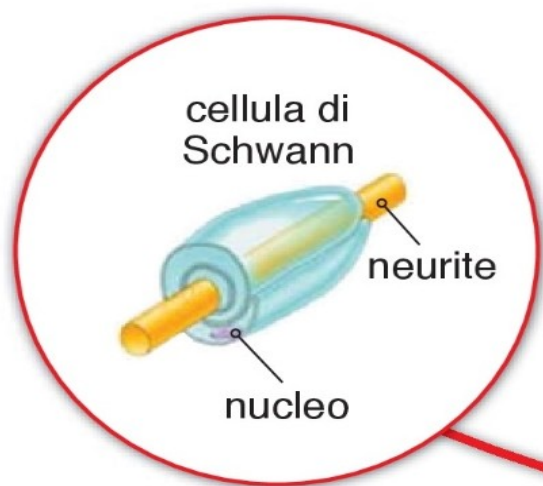

**Potrete rivedere tutte
le video-chiacchierate
degli ultimi anni
(e molto altro)**

**di Tarcisio Niglio
andando sul sito**

tarcisioniglio.it